



High Tibial Osteotomy in Combination With Chondrogenesis After Stem Cell Therapy: A Histologic Report of 8 Cases

Khay-Yong Saw, M.Ch.Orth., F.R.C.S.(Edin), Adam Anz, M.D.,
Caroline Siew-Yoke Jee, Ph.D.(Lond), Reza Ching-Soong Ng, M.D.,
Norhafizah Mohtarrudin, M.B.B.S., M.Path., and
Kunasegaran Ragavanaidu, M.B.B.S., M.Path.

Purpose: To histologically evaluate the quality of articular cartilage regeneration from the medial compartment after arthroscopic subchondral drilling followed by postoperative intra-articular injections of autologous peripheral blood stem cells (PBSCs) and hyaluronic acid with concomitant medial open-wedge high tibial osteotomy (HTO) in patients with varus deformity of the knee joint. **Methods:** Eight patients with varus deformity of the knee joint underwent arthroscopic subchondral drilling of International Cartilage Repair Society (ICRS) grade 4 bone-on-bone lesions of the medial compartment with concomitant HTO. These patients were part of a larger pilot study in which 18 patients underwent the same procedure. PBSCs were harvested and cryopreserved preoperatively. At 1 week after surgery, 8 mL of PBSCs was mixed with 2 mL of hyaluronic acid and injected intra-articularly into the knee joint; this was repeated once a week for 5 consecutive weeks. Three additional intra-articular injections were administered weekly at intervals of 6, 12, and 18 months postoperatively. Informed consent was obtained at the time of hardware removal for opportunistic second-look arthroscopy and chondral biopsy. Biopsy specimens were stained with H&E, safranin O, and immunohistochemical staining for type I and II collagen. Specimens were graded using the 14 components of the ICRS Visual Assessment Scale II, and a total score was obtained. **Results:** Second-look arthroscopy showed satisfactory healing of the regenerated cartilage. Histologic analysis showed significant amounts of proteoglycan and type II collagen. The total ICRS Visual Assessment Scale II histologic scores comparing the regenerated articular cartilage (mean, 1,274) with normal articular cartilage (mean, 1,340) indicated that the repair cartilage score approached 95% of the normal articular cartilage score. There were no infections, delayed unions, or nonunions. **Conclusions:** Chondrogenesis with stem cells in combination with medial open-wedge HTO for varus deformity correction of the knee joint regenerates cartilage that closely resembles the native articular cartilage. **Level of Evidence:** Level IV, therapeutic case series.

Medial-compartment osteoarthritis due to varus deformity of the knee joint is a common orthopaedic presentation. Because of varus malalignment, accelerated degeneration of the medial compartment

occurs.¹ Left untreated, varus deformity progresses and leads to significant clinical symptoms and deformity that warrant surgical intervention.

Previous publications have investigated the morphologic and histologic results of cartilage regeneration after high tibial osteotomy (HTO) with variable results, including cohorts with and without concomitant cartilage repair techniques.²⁻⁹ However, studies evaluating cartilage repair techniques with concomitant HTO are limited,^{4-6,9,10} and research using the International Cartilage Repair Society Visual Assessment Scale II (ICRS II) grading system with comparison to normal cartilage is lacking.

Recent animal and clinical research has focused on the use of stem cells to augment cartilage repair techniques.¹¹⁻¹⁹ Studies have shown success with combining arthroscopic marrow stimulation and

From the Kuala Lumpur Sports Medicine Centre (K-Y.S., C.S-Y.J., R.C-S.N.), Kuala Lumpur, Malaysia; Andrews Research and Education Institute (A.A.), Gulf Breeze, Florida, U.S.A.; and Department of Pathology, Universiti Putra Malaysia (N.M.), Serdang, Malaysia; and Genomed (K.R.), Klang, Malaysia.

The authors report that they have no conflicts of interest in the authorship and publication of this article.

Received October 14, 2014; accepted March 19, 2015.

Address correspondence to Khay-Yong Saw, M.Ch.Orth., F.R.C.S., Kuala Lumpur Sports Medicine Centre, Seventh Floor, Wisma Perintis, 47 Jalan Dungun, Damansara Heights, 50490 Kuala Lumpur, Malaysia. E-mail: sportsclinic@hotmail.com

© 2015 by the Arthroscopy Association of North America

0749-8063/14870/\$36.00

<http://dx.doi.org/10.1016/j.arthro.2015.03.038>

postoperative intra-articular injections of stem cells in combination with hyaluronic acid (HA).^{14,19-25} We have previously published our clinical results involving a case series and a randomized controlled trial after arthroscopic subchondral drilling in combination with postoperative intra-articular injections of peripheral blood stem cells (PBSCs) and HA. The randomized controlled trial used all 14 parameters of the ICRS II and concluded that the intervention group with stem cell therapy (PBSCs plus HA) showed a statistically significantly higher ICRS II score compared with the control group (HA).²¹ Our results have shown that this technique is able to regenerate repair tissue that resembles hyaline cartilage^{20,21} as opposed to fibrocartilage or a hybrid of hyaline and fibrocartilage, which is produced after microfracture alone.^{24,25} This paved the way to combine this developed technique addressing large and complex International Cartilage Repair Society (ICRS) grade 4 bone-on-bone kissing lesions of the medial compartment with concomitant medial open-wedge HTO in patients with varus deformity of the knee joint.

The purpose of this study was to histologically evaluate the quality of articular cartilage regeneration from the medial compartment after arthroscopic subchondral drilling followed by postoperative intra-articular injections of autologous PBSCs and HA with concomitant medial open-wedge HTO in patients with varus deformity of the knee joint. We hypothesized that combining HTO with the developed cartilage repair technique would regenerate repair cartilage that closely resembled the normal articular cartilage.

Methods

Patient Selection

This study was a retrospective study with data collected from the outpatient department of the first author (K-Y.S.). The cases selected for this histologic study satisfied all of the following inclusion criteria: preoperative medial-compartment ICRS grade 4 bone-on-bone lesions, previous chondrogenesis with stem cells over the medial compartment with concomitant open-wedge HTO, and willingness to provide informed consent for second-look arthroscopy with chondral biopsy during hardware removal. The exclusion criteria were cases in which chondrogenesis was limited to either the medial femoral condyle alone or the medial tibial plateau alone, cases in which the postoperative injection protocol was not adhered to, and the absence of informed consent for chondral biopsy.

Indications for HTO

Radiographs with standard weight-bearing anteroposterior (AP), lateral, and merchant views of the affected knee joint were taken. A weight-bearing longitudinal radiograph of the lower limb in the coronal

plane was taken to assess the degree of varus deformity of the knee joint, as shown in Figure 1A. We assessed the longitudinal axis alignment by drawing a line from the center of the hip to the center of the ankle joint. The weight-bearing line drawn across the tibial plateau (Fig 1A) can be used to determine any change in the percentage of weight bearing, as well as the axis alignment²⁶ (Fig 2). HTO is indicated in patients with significant varus deformity defined as a weight-bearing longitudinal axis equal to or greater than the 50% mark,²⁶ as shown in Figure 2.

The surgical indications were as follows: symptomatic medial-compartment discomfort, varus deformity such that the weight-bearing longitudinal axis is equal to or greater than the 50% mark and equal to or less than the 100% mark as shown in Figure 2, ICRS grade 4 chondral lesions of either the medial femoral condyle or the medial tibial plateau (or both), and age 18 to 60 years. Contraindications included patients with ligamentous instability, advanced tricompartmental osteoarthritis with significant bone loss over the medial compartment such that total knee arthroplasty was indicated, a history of knee infection, gross bone defects, and

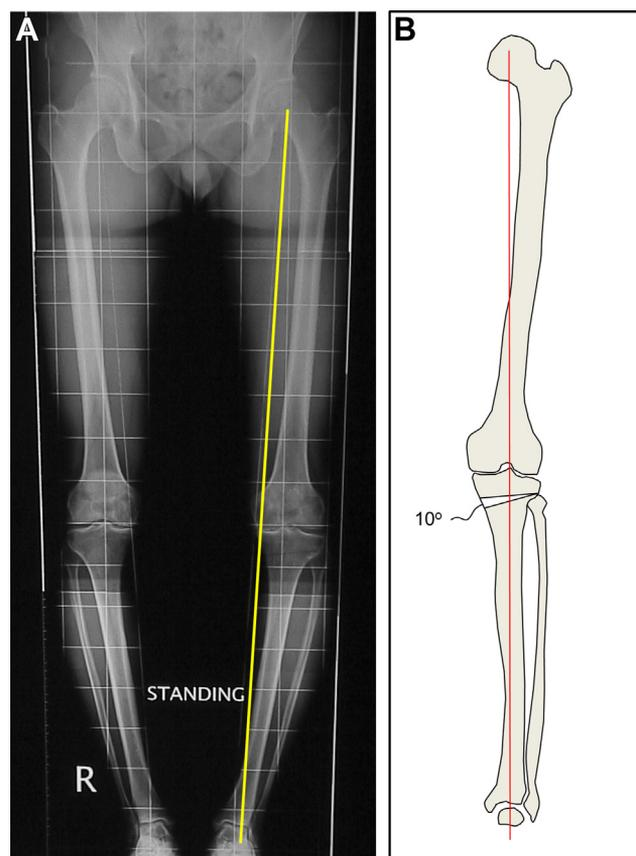

Fig 1. Preoperative planning showing (A) radiograph of long leg standing view to assess longitudinal axis alignment in the coronal plane as indicated by the yellow line and (B) traced longitudinal axis for planned open-wedge high tibial osteotomy.

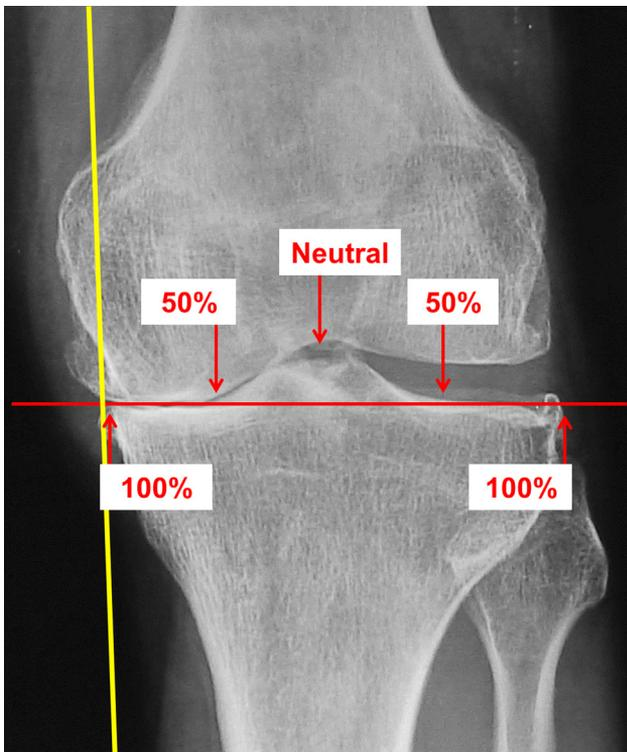

Fig 2. Radiograph showing significant varus deformity defined as the weight-bearing longitudinal axis in the coronal plane being equal to or greater than the 50% mark. The horizontal red line represents the point at which the longitudinal axis, as shown in Figure 1A, crosses the tibial plateau. The yellow line represents the axis alignment, as shown in Figure 1A.

rheumatoid arthritis. Chondral lesions were graded according to the ICRS Cartilage Injury Evaluation Package.²⁷ The diagnosis of chondral injury was made after clinical, radiographic, and magnetic resonance imaging (MRI) and was confirmed during arthroscopy. The advantages together with the disadvantages of HTO versus knee arthroplasty were discussed.

Preoperative Planning for HTO

Traditionally, overcorrection of the mechanical axis past neutral to the Fujisawa point has been

recommended with HTO.²⁸ The necessary angular correction was calculated from the preoperative long leg radiographs (Fig 1B). With the ability to regenerate repair cartilage in the medial compartment,²⁰ the final longitudinal axis correction in this study was planned to neutral in the coronal plane (Fig 1B). The average open-wedge angular correction was 10° (range, 8° to 13°).

Filgrastim Administration, Apheresis, and Cryopreservation

Patients underwent stimulation with filgrastim, which is a granulocyte colony-stimulating factor; autologous PBSC harvesting by apheresis; and cryopreservation of the PBSCs at least 6 weeks before the surgical procedure. This is to allow recovery of the patient's own bone marrow before the major surgical procedure. The details of the harvesting procedure and cell preparation have been outlined in our previous publication.²⁰

Surgical Procedures

All surgical procedures were performed by the first author (K-Y.S.)^{20,21} with arthroscopic subchondral drilling of the chondral defects, meniscus surgery, and correction of lateral patellar maltracking by lateral patellar release when indicated. An example is shown in Figure 3, with Video 1 (available at www.arthroscopyjournal.org) showing the surgical technique of subchondral drilling in the medial compartment. The details of the surgical procedure have previously been published.^{20,29} Concomitant open-wedge HTO was performed after the arthroscopic procedure, and an appropriate sized synthetic cancellous bone graft (chronOS; DePuy Synthes, Warsaw, IN) was inserted into the HTO site after Tomofix fixation with a medial high tibial plate (DePuy Synthes).

Intra-articular Injections

At 1 week after surgery, 8 mL of cryopreserved autologous PBSCs was mixed with 2 mL of HA (Hyalgan; Fidia Farmaceutici, Abano Terme, Italy) and injected intra-articularly into the operated knee joint

Fig 3. Intraoperative arthroscopic views of the medial compartment of the left knee (same patient shown in Figs 1 and 2) (A) before and (B) after subchondral drilling and abrasion chondroplasty of the medial femoral condyle (MFC) and medial tibial plateau (MTP).



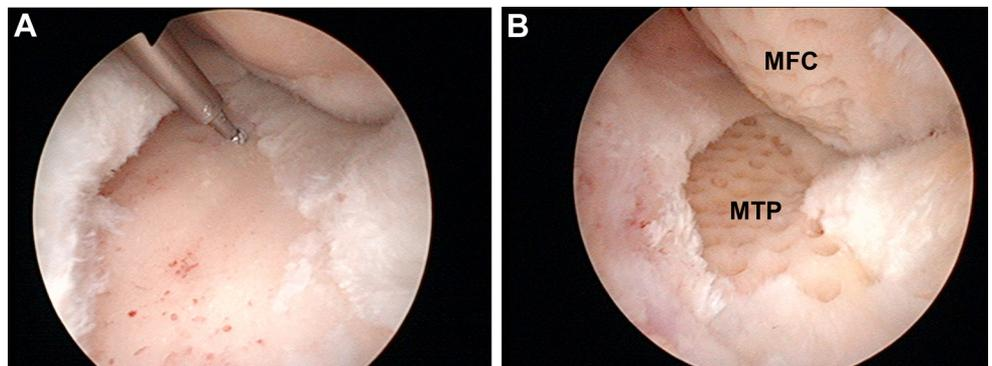

under aseptic conditions (clean room environment) in the outpatient clinic. Hemarthrosis was aspirated before the injection. This was repeated once a week for 5 weeks. At 6, 12, and 18 months after surgery, 3 additional weekly intra-articular injections comprising 4 mL of PBSCs and 2 mL of HA were given.

Postoperative Rehabilitation

One hour of cold therapy 2 to 3 times per day was initiated after surgery and continued throughout the first month after surgery. On the first postoperative day, a continuous passive motion machine was applied on the operated knee for 2 hours. This was continued daily for a period of 4 weeks. The range of motion on the continuous passive motion machine was initially set at 0° to 30° for the first 2 days after surgery; it normally progresses beyond 90° at 2 weeks as the clinical situation improves. Patients were instructed on crutch-assisted progressive partial weight bearing (initially 15 to 20 kg) for the first 2 weeks. This progressed to full weight bearing at 3 to 6 months depending on the amount of bone healing over the osteotomy site. The rationale behind early partial weight bearing is that it is essential for chondrogenesis, as shown in our previous publication.²⁰

Radiographs

Preoperative AP, lateral, and merchant views were taken. It is important to evaluate for lateral patellar maltracking; if present, this needs to be addressed with lateral patellar release at the time of arthroscopic surgery (Fig 4). Postoperative radiographs were taken on day 1; at 6 weeks, 3 months, and 6 months; and just before hardware removal. Serial radiographs were essential to visualize callus formation after osteotomy and to perform decision making as to the weight-bearing protocol.

We assess bone healing over the osteotomy site by the amount of bridging callus using standard weight-bearing AP and lateral radiographs. Bridging callus of more than 50% at the osteotomy site (AP view) from lateral to medial is deemed sufficient to allow full weight bearing on the operated leg. This is normally achieved at 3 to 4 months after surgery.

Second-Look Arthroscopy With Chondral Core Biopsy

Eight patients underwent second-look arthroscopy with chondral core biopsy. These were opportunistic biopsies performed during hardware removal. This is shown in Figure 5 A and B and Video 1 (available at www.arthroscopyjournal.org). Obtaining biopsy specimens from the medial femoral condyle was technically simpler compared with the medial tibial plateau because access to the medial femoral condyle is technically less challenging. For this reason, some cases only



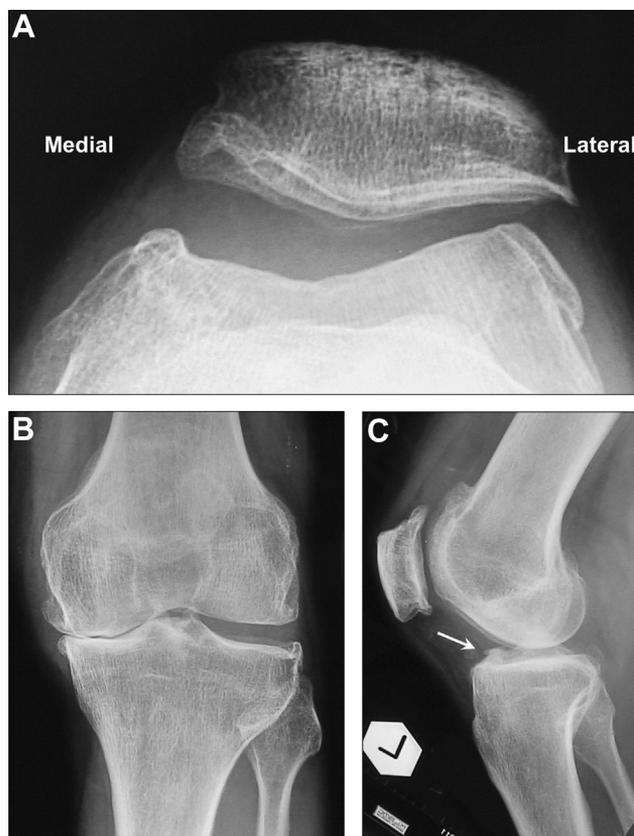

Fig 4. Preoperative radiographs showing (A) lateral patellar maltracking, (B) medial-compartment joint narrowing, and (C) intercondylar osteophyte blocking extension (arrow).

had biopsy specimens from the medial femoral condyle. Informed consent for chondral biopsy was obtained in addition to the consent for hardware removal.

Histologic Evaluation and Grading Using ICRS II

The staining method for the histologic samples has previously been described.²¹ The biopsy specimens were graded by 2 independent blinded histopathologists (N.M., K.S.) using all 14 components of the ICRS II. Light and polarized microscopy was used during the grading process. For each of the 14 ICRS II parameters, a score between 0 and 100 was given as described in the initial ICRS II publication.³⁰ To obtain an overall histologic quality score of the repaired tissue, we calculated a total score by summation of these 14 histologic parameters for each of the biopsy samples. Summation of the scoring system yields a maximum score of 1,400.

Six normal articular cartilage biopsy specimens were also obtained from 4 different patients who gave informed consent during our previous randomized controlled trial.²¹ Biopsy specimens were taken from areas deemed normal from preoperative MRI scans, as well as during arthroscopy. The biopsy samples were stained and graded according to the ICRS II for comparison.

Fig 5. (A) A preoperative coronal proton density fat suppression magnetic resonance image (1.5 T) of the left knee shows full-thickness cartilage loss and subchondral edema (asterisks) of the medial tibiofemoral joint. (B) A coronal proton density magnetic resonance image (3 T) of the same knee at 15 months after chondrogenesis and high tibial osteotomy shows full-thickness articular cartilage regeneration with isointense cartilage signal intensity (white arrow). The 3 osteochondral tracks represent the location of the chondral biopsy (black arrows). The biopsy of this patient (case 5 in Table 2) is shown in Video 1 (available at www.arthroscopyjournal.org).



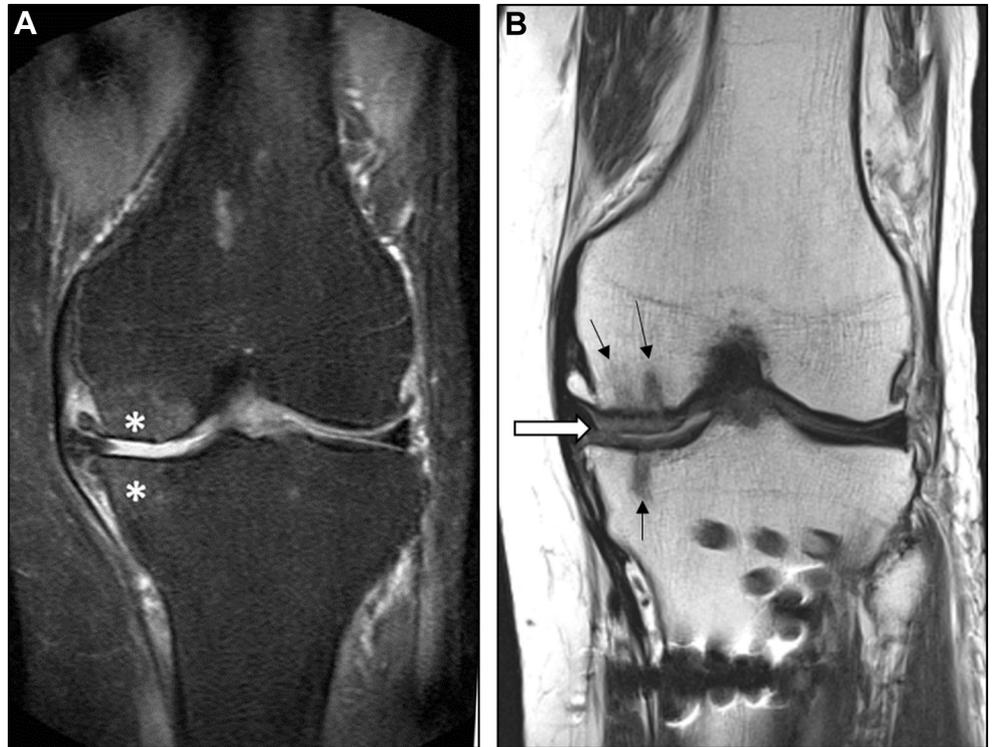

Statistics

Comparison of the total ICRS II score between the normal and HTO groups was evaluated with the nonparametric Wilcoxon (Mann-Whitney) test.

Results

Demographic Characteristics

The 8 patients in this case series were patients who gave informed consent to undergo hardware removal and opportunistic second-look arthroscopy for chondral biopsy. Institutional review board approval was obtained for the study. Preoperatively, the medial compartment of all knee joints involved ICRS grade 4 bone-on-bone lesions. The chondral defects were all diffuse large lesions involving at least one-third of the chondral surface of both the medial femoral condyle and medial tibial plateau (Figs 3 and 5A, and Video 1 [available at www.arthroscopyjournal.org]). The mean age at the time of surgery was 52.9 years, and there were 4 male and 4 female patients. The patients' demographic characteristics are presented in Table 1.

HTO was performed between the years 2008 and 2012 and biopsies between the years 2011 and 2014. During this period, 18 HTO cases were performed. At the time of biopsy, 6 cases still had the metalwork in place, 2 cases migrated abroad, 1 case only underwent subchondral drilling to the grade 4 medial femoral condyle lesion and had an intact medial tibial plateau (no subchondral drilling over the medial tibial plateau),

and 1 case did not conform to the postoperative injection regimen. These 10 cases were therefore not included in the study.

Radiographs

Serial radiographs showed bone healing at the osteotomy site that was normally completed by 3 to 6 months. There was no evidence of delayed union or nonunion. A progressive reappearance of the medial compartment was observed up to the 2-year time point. A case example is shown in Figure 6.

Second-Look Arthroscopy With Chondral Core Biopsy

Arthroscopically, the regenerated articular cartilage appeared smooth and had excellent integration with the surrounding native cartilage without any delamination. Video 1 (available at www.arthroscopyjournal.org) illustrates a second-look arthroscopy with chondral biopsy; an example of this is shown in Figure 7. The mean time from surgery to hardware removal and biopsy was 25.9 months (range, 15 to 58 months).

Table 1. Demographic Characteristics (n = 8)

Characteristic	Mean	SD	Range
Age, yr	52.9	2.4	50.0-56.0
Height, m	1.7	0.1	1.6-1.8
Weight, kg	66.5	12.3	51.0-87.7
BMI, kg/m ²	24.2	3.3	20.7-30.4

BMI, body mass index.

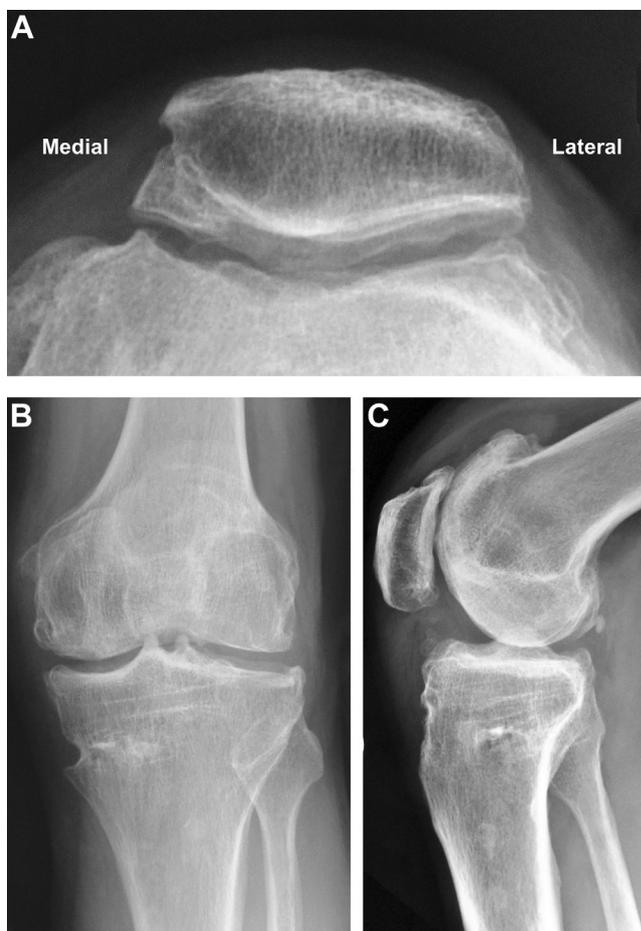

Fig 6. Postoperative radiographs (same patient shown in Fig 4) at 4 years after high tibial osteotomy with chondrogenesis and 2 years after metalwork removal, showing (A) improved patellofemoral tracking after lateral patellar release and (B, C) reappearance of the medial-compartment articulation with bone healing of the osteotomy site.

Histologic Evaluation With Grading Using ICRS II

On evaluation of the histologic results, the mean ICRS II score of 1,274 for the regenerated articular cartilage approaches 95% of the normal articular cartilage core biopsy scores (mean, 1,340) (Fig 8). Table 2 shows data regarding the biopsy samples and the associated ICRS II scores.

Although the ICRS II scoring system does not involve immunohistochemical staining for type I and type II collagen, we included these data in our study. All 17 biopsy samples from the 8 cases showed an abundance of proteoglycan and type II collagen, with a minor presence of type I collagen. These characteristics closely resemble those of the native articular cartilage. Nevertheless, tissue morphologic assessment on polarized light microscopy indicated stromal collagen bundles in varying proportions (Fig 7), showing that the presence of type II collagen did not reflect 100% of nonfibrous tissue morphology.

Statistics

Figure 9 shows the mean and median ICRS II values of the HTO cases and normal cartilage core biopsy scores. There was a statistically significant difference between the regenerated cartilage and normal cartilage biopsy specimens, with $P = .0065$.

Complications and Adverse Events

None of the patients had immediate postoperative deep vein thrombosis as diagnosed by duplex ultrasonography performed 1 day after surgery. There were also no postoperative infections, cases of delayed postoperative deep vein thrombosis, vascular injuries, delayed unions, or nonunions.

Discussion

This case series shows that stem cell therapy with marrow stimulation may have the ability to regenerate high-quality repair cartilage that approaches the normal articular cartilage in medial-compartment ICRS grade 4 bone-on-bone lesions after HTO. A biological approach to treating medial-compartment osteoarthritis in a varus knee joint is appealing, especially in younger patients who may not do well in the long-term with total knee arthroplasty. For traditional isolated open-wedge HTO, cartilage regeneration has been documented; however, morphologic fill and cartilage quality are variable.^{2,3,7,8} Previous histologic evaluations have documented that complete coverage can occur but fibrocartilage predominates.^{3,7,8} Whereas one previous evaluation used the O'Driscoll histologic score, methods of histologic scoring have been simple and inconsistent, with none of the previous studies using the ICRS II scoring system.

With the advancement of cartilage repair techniques, clinicians have sought to combine HTO with biological joint resurfacing.^{4-6,9,10} Akizuki et al.⁹ compared combined HTO and arthroscopic abrasion arthroplasty versus HTO alone. Although better morphologic scores were seen in the abrasion arthroplasty group, no difference was found in clinical scores between the groups and histologic examination showed a predominance of fibrocartilage in both groups. Sterett and Steadman¹⁰ evaluated clinical scores in patients treated with HTO and microfracture. Outcome scores were improved at 2 years, with no morphologic or histologic evaluation. Bauer et al.⁶ evaluated 5-year clinical and MRI morphologic scores in 18 patients treated with HTO in combination with matrix-induced autologous chondrocyte implantation. Patients with lateral-compartment and patellofemoral lesions were excluded. Although the scores for 4 of the 5 Knee Injury and Osteoarthritis Outcome Score domains were maintained at 5 years, overall graft survival and cartilage infill were poor, with good cartilage fill in only 33% of patients.

Image Location	Intra-operative	2 years	H&E	Tissue morphology	Safranin-O	Collagen I	Collagen II
MFC							
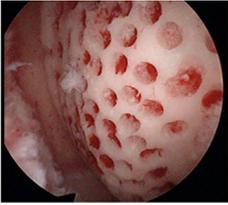

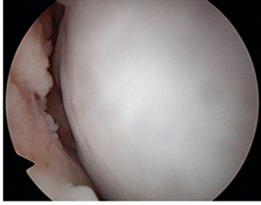

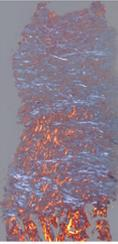

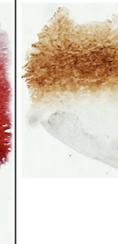

MTP							

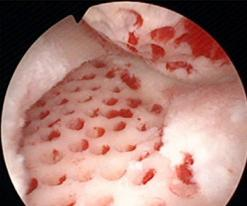

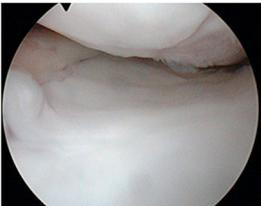

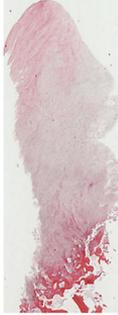

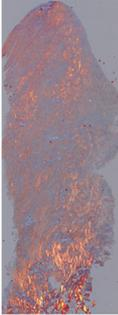

Fig 7. Findings of second-look arthroscopy and histologic assessment of medial femoral condyle (MFC) and medial tibial plateau (MTP) at 2 years in a 49-year-old male patient (same patient shown in Figs 4 and 6).

Two previous studies have investigated the addition of stem cells to HTO.^{4,5} Wong et al.⁴ compared the addition of 1 injection of cultured bone marrow-derived mesenchymal stem cells (MSCs) and

HA at the 3-week time point versus 1 injection of HA. Magnetic Resonance Observation of Cartilage Repair Tissue MRI scoring at 1 year was better in the stem cell group, and International Knee Documentation

No.	H&E	Tissue morphology	Safranin-O	Collagen I	Collagen II
1					

2					

Fig 8. Examples of normal cartilage histologic findings.

Table 2. Data Regarding Biopsy Samples From MFC and MTP

Case No.	Time of Biopsy (After Initial Surgery), mo	Location of Biopsy	Mean ICRS II Score by Biopsy Site	Mean ICRS II Score Overall
1	30	MFC	1,250	1,250
2	58	MFC	1,230	1,230
3	15	MFC	1,285	1,270
		MTP	1,255	
4	25	MFC	1,265	1,258
		MTP	1,250	
5	15	MFC	1,300	1,318
		MFC	1,338	
		MTP	1,318	
6	21	MFC	1,263	1,286
		MFC	1,315	
		MTP	1,280	
7	22	MFC	1,278	1,260
		MFC	1,243	
8	21	MFC	1,320	1,321
		MFC	1,325	
		MTP	1,318	

ICRS II, International Cartilage Repair Society Visual Assessment Scale II; MFC, medial femoral condyle; MTP, medial tibial plateau.

Committee scores were better in the stem cell group after adjustment for age, baseline scoring, and time of assessment. Koh et al.⁵ compared Knee Injury and Osteoarthritis Outcome Scores and morphologic scores by second-look arthroscopy in a group treated with HTO and a platelet-rich plasma injection at the end of surgery versus a group treated with HTO and an injection of adipose-derived stem cells and platelet-rich plasma at the end of surgery. Clinical scores and morphologic scores were mildly improved; however, coverage remained partial in most cases with repair tissue described as fibrocartilage.

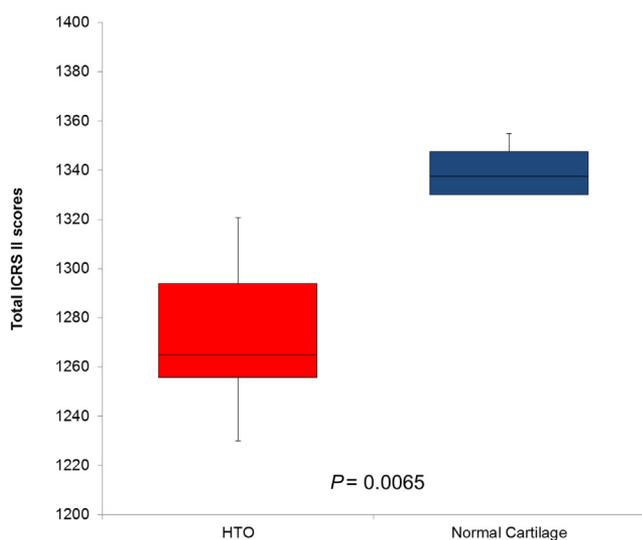

Fig 9. Box plot comparing International Cartilage Repair Society Visual Assessment Scale II (ICRS II) scores of high tibial osteotomy (HTO) cases versus normal articular cartilage ($P = .0065$).

The methods presented in our study differ from previous stem cell studies because the protocol involved multiple stem cell injections up to 18 months. Histologic studies involving cell therapy suggested that the process of chondrogenesis is still maturing at 24 months.³¹ We theorize that the primary mechanism of delayed injections through the 18-month period in our case series involves the trophic paracrine benefits of PBSCs to enhance cartilage maturation. In our postoperative injection protocol, the delayed injections at 6 months and beyond involved 4 mL of PBSCs as opposed to 8 mL for the first 5 weeks. The rationale for this is that in the first 5 weeks after surgery, the volume of the hemarthrosis aspirated before injection is normally between 10 and 50 mL and therefore a 10-mL intra-articular injection (8 mL of PBSCs plus 2 mL of HA) does not result in significant discomfort. Beyond 6 months, synovial fluid aspiration is minimal, and in our experience, an intra-articular injection of 6 mL (4 mL of PBSCs plus 2 mL of HA) is generally more comfortable.

When PBSCs are harvested by apheresis, the product comprises hematopoietic stem cells (HSCs), MSCs, white blood cells, platelets, growth factors, and a small percentage of red blood cells.^{32,33} PBSCs are able to differentiate into the mesenchymal lineage including cartilage, bone, and adipose tissue in vitro,^{34,35} with clinical studies showing PBSCs' potential for cartilage repair.^{14,15,20,21} The chondrocyte differentiation potential of stem cells derived from both peripheral blood and bone marrow has been shown to be similar in both in vitro and in vivo studies.^{36,37} HSCs, MSCs, and growth factors in PBSCs play an important role in differentiating cells to initiate chondrogenesis, as well as providing paracrine effects to maturing repair tissue.^{38,39}

Under normal situations, the bone marrow maintains the niche and equilibrium of stem cell production in the body,⁴⁰ and this balance of quiescent and activated stem cells is maintained throughout life. During injury, quiescent stem cells from tissue cell niches or bone marrow can be mobilized into the bloodstream or from neighboring stem cell niches to respond to injury signals and “home in” to the injury site. This is followed by events of proliferation, self-renewal, and differentiation to repair injured or regenerate damaged tissues.^{41,42} This endogenous cell homing mechanism is naturally occurring, and it is the body’s innate ability to regenerate. However, the potential for regeneration is limited without external stimulation,^{41,43,44} possibly because of an age-related decline in the regenerative capacity of the endogenous stem cell population. When intra-articular PBSCs are injected into the knee joint, regeneration is initiated by exogenous HSCs in PBSCs, as well as from migrating endogenous bone marrow MSCs. The direct access channels to the bone marrow through subchondral drilling allow the endogenous bone marrow MSCs to migrate into the blood clot scaffold along the drilled channels and eliminate the difficulty in recruiting a sufficient number of MSCs traveling through the peripheral blood circulation to the injury site.^{42,45,46} There is evidence that exogenous MSCs are able to augment endogenous MSC recruitment.^{47,48} Similarly, we believe that the exogenous HSCs through intra-articular PBSC injections enhance endogenous MSC recruitment from the bone marrow to the drill sites. We theorize that HA enhances the matrix substance and continuous passive motion aids joint movement and provides chemical and cellular signals for chondrogenesis.^{21,29,49} Early partial to full weight bearing is essential for remodeling and aligning the collagen fibrils along the axis of weight transmission.²⁰

This study differs from previous studies in its use of the ICRS II grading system to evaluate cartilage repair tissue with normal cartilage for comparison. With increasing attention being paid to the improvement of cartilage repair techniques, the ICRS developed a grading system using a visual assessment scale in 2003, the ICRS I, for the purposes of evaluating cartilage repair. A modified version, the ICRS Visual Assessment Scale II (ICRS II) grading system, was proposed in 2010 to expand the scoring from 6 grading components to 14 components.³⁰ The use of the ICRS II grading system has been limited.^{21,50-52} Cartilage grading systems attempt to quantify and compare the repaired tissue with normal cartilage (Fig 8, Table 3) by evaluating tissue morphology, integration, and composition. In contrast to articular hyaline cartilage, fibrocartilage is made up of disorganized type I collagen fibers with a heterogeneous background often including vascular channels. When chondral biopsy specimens are

Table 3. ICRS II Scores for Consented Normal Cartilage Biopsy Specimens

Age When Biopsy Sample Was Obtained, yr	Location of Biopsy	Mean ICRS II Score by Biopsy Site	Mean ICRS II Score Overall
39	MT	1,330	1,330
47	MFC	1,330	1,330
50	MFC	1,390	1,345
	MFC	1,300	
43	LPF	1,330	1,355
	LPF	1,380	

ICRS II, International Cartilage Repair Society Visual Assessment Scale II; LPF, lateral patellar facet; MFC, medial femoral condyle; MT, medial trochlea.

evaluated with the ICRS II grading system, chondrogenesis in the medial compartment after stem cell therapy and HTO can approximate 91% (range, 88% to 94%) of a perfect score (total score of 1,400 for the 14 parameters in the ICRS II combined) whereas normal cartilage approximates 96% (range, 95% to 97%) of a perfect score. Figure 9 shows a box-plot comparison of the ICRS II scores between the HTO cases and normal cartilage, with normal cartilage showing better scores with statistical significance of $P = .0065$.

The long-term results of combining chondrogenesis with HTO for medial-compartment osteoarthritis remain to be seen. In addition to regenerating high-quality articular cartilage, neutral longitudinal axis correction in the coronal plane has the benefit of restoring normal alignment of the knee joint. Long-term results theoretically should not be worse than currently published results of standard HTO cases, whereby it has been reported that the survivorship of osteotomy ranges from 75% to 95% up to 5 years and from 51% to 98% at 10 years.⁵³⁻⁶¹

The trial design for a phase II randomized controlled trial using the described technique has just been approved by the US Food and Drug Administration involving the institutions of the first and second authors (K-Y.S. and A.A.), the first author being the principal investigator. This trial will involve large chondral lesions, multiple lesions including ICRS grade 4 bone-on-bone chondral defects with comparison to a control group. Time will tell whether this technology will be efficacious as compared with the currently available methods for cartilage repair.

Limitations

This case series is a retrospective, nonrandomized histologic review, representing Level IV evidence. Although Level IV evidence is useful for making inferences about efficacy and determining the safety of a therapy, conclusions regarding efficacy are weak because of the lack of a control group. A second

limitation is the small sample size. Because the technique is an evolving cartilage repair technology,^{20,21,29,49,62} we found it difficult to recruit patients for biopsy, outside of patients presenting with hardware needing removal. Because the case series was obtained from opportunistic biopsies performed at different time points during metalwork removal, it was difficult to correlate the histologic findings with the functional clinical scores. The main focus of this case series is to share the knowledge that grade 4 bone-on-bone lesions are treatable arthroscopically while regenerating repair cartilage approaching normal articular cartilage histologically. Long-term follow-up is required for these patients to assess the longitudinal functional outcome of the regenerated articular cartilage.

Conclusions

Chondrogenesis with stem cells in combination with medial open-wedge HTO for varus deformity correction of the knee joint regenerates cartilage that closely resembles the native articular cartilage.

Acknowledgment

The authors thank Dr. Sharon W. S. Chen (Info Analytic, Kuala Lumpur, Malaysia) for the statistical analysis. In addition, they appreciatively acknowledge Casandra S. W. Tan and Amal Mohd Dawam for their support in capturing the histologic images and Dr. Soo Fin Low for the MRI images.

References

- Jackson JP, Waugh W, Green JP. High tibial osteotomy for osteoarthritis of the knee. *J Bone Joint Surg Br* 1969;51:88-94.
- Jung W-H, Takeuchi R, Chung C-W, et al. Second-look arthroscopic assessment of cartilage regeneration after medial opening-wedge high tibial osteotomy. *Arthroscopy* 2014;30:72-79.
- Wakabayashi S, Akizuki S, Takizawa T, Yasukawa Y. A comparison of the healing potential of fibrillated cartilage versus eburnated bone in osteoarthritic knees after high tibial osteotomy: An arthroscopic study with 1-year follow-up. *Arthroscopy* 2002;18:272-278.
- Wong KL, Lee KBL, Tai BC, Law P, Lee EH, Hui JHP. Injectable cultured bone marrow-derived mesenchymal stem cells in varus knees with cartilage defects undergoing high tibial osteotomy: A prospective, randomized controlled clinical trial with 2 years' follow-up. *Arthroscopy* 2013;29:2020-2028.
- Koh YG, Kwon OR, Kim YS, et al. Comparative outcomes of open-wedge high tibial osteotomy with platelet-rich plasma alone or in combination with mesenchymal stem cell treatment: A prospective study. *Arthroscopy* 2014;30:1453-1460.
- Bauer S, Khan RJ, Ebert JR, et al. Knee joint preservation with combined neutralising high tibial osteotomy (HTO) and matrix-induced autologous chondrocyte implantation (MACI) in younger patients with medial knee osteoarthritis: A case series with prospective clinical and MRI follow-up over 5 years. *Knee* 2012;19:431-439.
- Kanamiya T, Naito M, Hara M, Yoshimura I. The influences of biomechanical factors on cartilage regeneration after high tibial osteotomy for knees with medial compartment osteoarthritis: Clinical and arthroscopic observations. *Arthroscopy* 2002;18:725-729.
- Koshino T, Wada S, Ara Y, Saito T. Regeneration of degenerated articular cartilage after high tibial valgus osteotomy for medial compartmental osteoarthritis of the knee. *Knee* 2003;10:229-236.
- Akizuki S, Yasukawa Y, Takizawa T. Does arthroscopic abrasion arthroplasty promote cartilage regeneration in osteoarthritic knees with eburnation? A prospective study of high tibial osteotomy with abrasion arthroplasty versus high tibial osteotomy alone. *Arthroscopy* 1997;13:9-17.
- Sterett W, Steadman JR. Chondral resurfacing and high tibial osteotomy in the varus knee. *Am J Sports Med* 2004;32:1243-1249.
- Wakitani S, Okabe T, Horibe S, et al. Safety of autologous bone marrow-derived mesenchymal stem cell transplantation for cartilage repair in 41 patients with 45 joints followed for up to 11 years and 5 months. *J Tissue Eng Regen Med* 2011;5:146-150.
- Yamasaki S, Mera H, Itokazu M, Hashimoto Y, Wakitani S. Cartilage repair with autologous bone marrow mesenchymal stem cell transplantation: Review of preclinical and clinical studies. *Cartilage* 2014;5:196-202.
- Deng M-W, Wei S-J, Yew T-L, et al. Cell therapy with G-CSF mobilized stem cells in a rat osteoarthritis model. *Cell Transplant* in press, available online 24 March, 2014. doi:10.3727/096368914X680091.
- Turajane T, Chaweewannakorn U, Larbpaiboonpong V, et al. Combination of intra-articular autologous activated peripheral blood stem cells with growth factor addition/preservation and hyaluronic acid in conjunction with arthroscopic microdrilling mesenchymal cell stimulation improves quality of life and regenerates articular cartilage in early osteoarthritic knee disease. *J Med Assoc Thai* 2013;96:580-588.
- Fu WL, Ao YF, Ke XY, et al. Repair of large full-thickness cartilage defect by activating endogenous peripheral blood stem cells and autologous periosteum flap transplantation. *Knee* 2014;21:609-612.
- Cook JL, Hung CT, Kuroki K, et al. Animal models of cartilage repair. *Bone Joint Res* 2014;3:89-94.
- Liao Y, Zhang XL, Li L, Shen FM, Zhong MK. Stem cell therapy for bone repair: A systematic review and meta-analysis of preclinical studies with large animal models. *Br J Clin Pharmacol* 2014;78:718-726.
- Madeira C, Santhagunam A, Salgueiro JB, Cabral JM. Advanced cell therapies for articular cartilage regeneration. *Trends Biotechnol* 2015;33:35-42.
- Lubowitz JH, Provencher MT, Poehling GG. Two steps forward, one step back. *Arthroscopy* 2011;27:1453-1455.
- Saw K-Y, Anz AW, Merican S, et al. Articular cartilage regeneration with autologous peripheral blood progenitor cells and hyaluronic acid after arthroscopic subchondral drilling: A report of 5 cases with histology. *Arthroscopy* 2011;27:493-506.

21. Saw K-Y, Anz AW, Jee CS-Y, et al. Articular cartilage regeneration with autologous peripheral blood stem cells versus hyaluronic acid: A randomized controlled trial. *Arthroscopy* 2013;29:684-694.
22. Lee KB, Wang VT, Chan YH, Hui JH. A novel, minimally invasive technique of cartilage repair in the human knee using arthroscopic microfracture and injections of mesenchymal stem cells and hyaluronic acid—A prospective comparative study on safety and short-term efficacy. *Ann Acad Med Singapore* 2012;41:511-517.
23. Lubowitz JH, Provencher MT, Poehling GG. Stem cells in the knee. *Arthroscopy* 2013;29:609-610.
24. Freedman KB, Coleman SH, Olenc C, Cole BJ. The biology of articular cartilage injury and the microfracture technique for the treatment of articular cartilage lesions. *Semin Arthroplasty* 2002;13:202-209.
25. Steadman JR, Briggs KK, Rodrigo JJ, Kocher MS, Gill TJ, Rodkey WG. Outcomes of microfracture for traumatic chondral defects of the knee: Average 11-year follow up. *Arthroscopy* 2003;19:477-484.
26. Steadman JR. Microfracture. In: Feagin JA Jr, Steadman JR, eds. *The crucial principles in care of the knee*. Philadelphia: Lippincott Williams & Wilkin, 2008;129-154.
27. ICRS cartilage injury evaluation package. Available at www.cartilage.org/_files/contentmanagement/ICRS_evaluation.pdf. Accessed October 8, 2014.
28. Donnelly M, Whelan D, Waddell J. High tibial osteotomy. In: Waddell JP, ed. *The role of osteotomy in the correction of congenital and acquired disorders of the skeleton*. Rijeka, Croatia: InTech, 2012;130-150.
29. Saw KY, Anz AW, Stabile K, et al. Articular cartilage regeneration with stem cells. In: Dragoo JL, ed. *Modern arthroscopy*. Rijeka, Croatia: InTech, 2011;130-174.
30. Mainil-Varlet P, Van Damme B, Nestic D, Knutsen G, Kandel R, Roberts S. A new histology scoring system for the assessment of the quality of human cartilage repair: ICRS II. *Am J Sports Med* 2010;38:880-890.
31. Gobbi A, Karnatzikos G, Scotti C, Mahajan V, Mazzucco L, Grigolo B. One-step cartilage repair with bone marrow aspirate concentrated cells and collagen matrix in full-thickness knee cartilage lesions: Results at 2-year follow-up. *Cartilage* 2011;2:286-299.
32. Rowley SD, Yu J, Gooley T, et al. Trafficking of CD34+ cells into the peripheral circulation during collection of peripheral blood stem cells by apheresis. *Bone Marrow Transplant* 2001;28:649-656.
33. Stroncek DF, Clay ME, Smith J, et al. Composition of peripheral blood progenitor cell components collected from healthy donors. *Transfusion* 1997;37:411-417.
34. Lund TC, Tolar J, Orchard PJ. Granulocyte colony-stimulating factor mobilized CFU-F can be found in the peripheral blood but have limited expansion potential. *Haematologica* 2008;93:908-912.
35. Kassis I, Zangi L, Rivkin R, et al. Isolation of mesenchymal stem cells from G-CSF-mobilized human peripheral blood using fibrin microbeads. *Bone Marrow Transplant* 2006;37:967-976.
36. Chong PP, Selvaratnam L, Abbas AA, Kamarul T. Human peripheral blood derived mesenchymal stem cells demonstrate similar characteristics and chondrogenic differentiation potential to bone marrow derived mesenchymal stem cells. *J Orthop Res* 2012;30:634-642.
37. Fu WL, Zhou CY, Yu JK. A new source of mesenchymal stem cells for articular cartilage repair: MSCs derived from mobilized peripheral blood share similar biological characteristics in vitro and chondrogenesis in vivo as MSCs from bone marrow in a rabbit model. *Am J Sports Med* 2014;42:592-601.
38. Turajane T, Thitiset T, Honsawek S, Chaveewanakorn U, Aojanepong J, Papadopoulos KI. Assessment of chondrogenic differentiation potential of autologous activated peripheral blood stem cells on human early osteoarthritic cancellous tibial bone scaffold. *Musculoskelet Surg* 2004;98:35-43.
39. Mehrotra M, Williams CR, Ogawa M, LaRue AC. Hematopoietic stem cells give rise to osteo-chondrogenic cells. *Blood Cells Mol Dis* 2013;50:41-49.
40. Kränkel N, Spinetti G, Amadesi S, Madeddu P. Targeting stem cell niches and trafficking for cardiovascular therapy. *Pharmacol Ther* 2011;129:62-81.
41. Mao JJ, Stosich MS, Moioli EK, et al. Facial reconstruction by biosurgery: Cell transplantation versus cell homing. *Tissue Eng Part B Rev* 2010;16:257-262.
42. Smart N, Riley PR. The stem cell movement. *Circ Res* 2008;102:1155-1168.
43. Griffith LG, Naughton G. Tissue engineering current challenges and expanding opportunities. *Science* 2002;295:1009-1014.
44. Lutolf MP, Gilbert PM, Blau HM. Designing materials to direct stem-cell fate. *Nature* 2009;462:433-441.
45. Laird DJ, von Andrian UH, Wagers AJ. Stem cell trafficking in tissue development, growth, and disease. *Cell* 2008;132:612-630.
46. Khaldoyanidi S. Directing stem cell homing. *Cell Stem Cell* 2008;2:198-200.
47. Parekkadan B, Milwid JM. Mesenchymal stem cells as therapeutics. *Annu Rev Biomed Eng* 2010;12:87-117.
48. Fong ELS, Chan CK, Goodman SB. Stem cell homing in musculoskeletal injury. *Biomaterials* 2011;32:395-409.
49. Saw KY, Hussin P, Loke SC, et al. Articular cartilage regeneration with autologous marrow aspirate and hyaluronic acid: An experimental study in a goat model. *Arthroscopy* 2009;25:1391-1400.
50. Gigante A, Calcagno S, Cecconi S, Ramazzotti D, Manzotti S, Enea D. Use of collagen scaffold and autologous bone marrow concentrate as a one-step cartilage repair in the knee: Histological results of second-look biopsies at 1 year follow-up. *Int J Immunopathol Pharmacol* 2011;24:69-72 (suppl 2).
51. Enea D, Cecconi S, Busilacchi A, Manzotti S, Gesita R, Gigante A. Matrix-induced autologous chondrocyte implantation (MACI) in the knee. *Knee Surg Sports Traumatol Arthrosc* 2012;20:862-869.
52. McCarthy HS, Roberts S. A histological comparison of the repair tissue formed when using either Chondrogide® or periosteum during autologous chondrocyte implantation. *Osteoarthritis Cartilage* 2013;21:2048-2057.
53. Coventry MB, Ilstrup DM, Wallrichs SL. Proximal tibial osteotomy. A critical long-term study of eighty-seven cases. *J Bone Joint Surg Am* 1993;75:196-201.
54. Billings A, Scott DF, Camargo MP, Hofmann AA. High tibial osteotomy with a calibrated osteotomy guide, rigid

- internal fixation, and early motion: Long-term follow-up. *J Bone Joint Surg Am* 2000;82:70-79.
55. Naudie D, Bourne RB, Rorabeck CH, Bourne TJ. The Install Award: Survivorship of the high tibial valgus osteotomy: A 10- to 22-year follow up study. *Clin Orthop Relat Res* 1999;367:18-27.
 56. Tang WC, Henderson IJ. High tibial osteotomy: Long term survival analysis and patients' perspective. *Knee* 2005;12: 410-414.
 57. Papachristou G, Plessas S, Sourlas J, et al. Deterioration of long-term results following high tibial osteotomy in patients under 60 years of age. *Int Orthop* 2006;30:403-408.
 58. Gstöttner M, Pedross F, Liebensteiner M, Bach C. Long term outcome after high tibial osteotomy. *Arch Orthop Trauma Surg* 2008;128:111-115.
 59. Akizuki S, Shibakawa A, Takizawa T, Yamazaki I, Horiuchi H. The long-term outcome of high tibial osteotomy: A ten- to 20-year follow-up. *J Bone Joint Surg Br* 2008;90:592-596.
 60. Hui C, Salmon L, Kok A, et al. Long-term survival of high tibial osteotomy for medial compartment osteoarthritis of the knee. *Am J Sports Med* 2011;39: 64-70.
 61. Niinimäki TT, Eskelinen A, Mann BS, Junnila M, Ohtonen P, Leppilähti J. Survivorship of high tibial osteotomy in the treatment of osteoarthritis of the knee: Finnish registry-based study of 3195 knees. *J Bone Joint Surg Br* 2012;94:1517-1521.
 62. Saw KY, Jee CSY. From 'blade runner' to 'stem-cell player' and beyond. *Bone Joint* 2013;2:6-11.